Supplement Figure 1. Low-field (0.23T) MRI device dimensions.





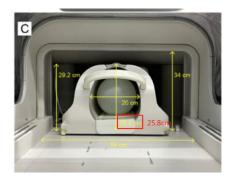

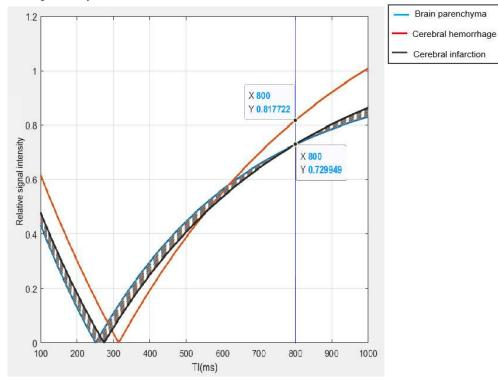

Supplement Figure 2. The changing signals of hemorrhagic, ischemic, and normal brain parenchyma based on inversion time values at 0.23-T MRI.